Research article

# BREAST FIBROMATOSIS: An uncommon begnin breast disease mimicking carcinoma

J.BEN HASSOUNA, H.BOUAZIZ, M.SLIMANE, A.HADIJI, B.LAAMOURI, M A.AYADI, H.BOUZAIENE, R.CHARGUI, A.GAMMOUDI\*, T.BEN DHIAB, K.RAHAL

Department of surgical oncology, Salah Azaiez institute, TUNIS, TUNISIA

\*Anatomopathology departement, Salah Azaiez institute, TUNIS, TUNISIA

E-mail: hadiji achraf@voila.fr



This work is licensed under a Creative Commons Attribution 4.0 International License.

# **Abstract**

Breast fibromatosis is exceedingly rare and often misdiagnosed, comprising only 0.2% of breast tumors. Extraabdominal fibromatosis is an uncommon benign breast lesion resembling an infiltrative carcinoma in its clinical
and radiological presentation. Positive diagnosis is provided by histology. The treatment is based on surgical
excision with wide margins to avoid recurrence of this locally aggressive tumor. The aim of this study was to
report difficulties encountered in the diagnosis and therapeutic particularities. We describe the clinical,
radiological and pathological features of a series of five cases of primary fibromatosis of the breast. All patients
were women of 38-59 years of age. None of the patients was affected by any genetic disorder characterized by
fibromatoses involving multiple sites, including breast. One patient had eight years ago a controlateral breast
carcinoma treated by mastectomy axillary lymphadenectomy, chemotherapy and radiotherapy. Other patient was
operated four years ago in the same breast and at the same quadrant for adenofibroma. The fibromatosis of the
breast, in all cases, presented as a monolateral solid nodule, clinically suspicious for malignancy in 4 patients
with no cutaneous and/or nipple retraction. Both echographic and mammographic examinations, revealed in 4
patients, solid masses with irregular margins but without calcifications, mimicking scirrhous carcinoma.. All
cases were surgically treated by lumpectomy. Histological examination revealed finger-like infiltrating margins
entrapping adjacent breast parenchyma and adipose tissue in all cases. The hallmark of the lesion was the

US Open Cancer & Tumor Journal Vol. 1, No. 1, October 2014, pp. 1-9,

Available online at <a href="http://arepub.com/Journals.php">http://arepub.com/Journals.php</a>

presence of bland-looking spindle cells, with a low mitotic index, organized in long sweeping and intersecting fascicles. Estrogen and progesterone receptor testing were not performed on the specimen in all case.

After a follow-up period ranging from 12 months to 16 years all patients are well and disease-free. In our series breast fibromatoses presented as a palpable masses suspicious for carcinoma clinically and radiolographically. Therapy remains primarily surgical, and core biopsy aided in operative planning.

**KEY WORDS:** breast fibromatosis, desmoid tumors, extraabdominal desmoid tumors, Breast imaging, Microbiopsy, Surgery, spindle cell tumors

### INTRODUCTION

Fibromatosis, which is also known as desmoid tumors (DTs) are extremely rare, with an incidence of less than 5 individuals per million of population per year (1, 2) comprising 3% of soft tissue tumors. These tumors usually affect the abdominal wall of parous women within 25 and 35 years of age. The mammary gland is one of the rarest sites in which fibromatosis has been described, representing a 4% of extra-abdominal DTs and only 0.2% of primary breast lesions (2, 3, 4). Age for diagnosis of breast fibromatosis is between 38 to 59 years.

# **METHODS**

We report 5 cases of primary fibromatoses of the breast treated between 1997 to 2013 in the Tunisian institute of carcinology, Salah Azaiez institute. For all cases, the original slides were reviewed by pathologist and diagnoses of desmoids tumors were confirmed; margin status was also assessed.

In patient with a prior history of breast cancer, available slides from the breast carcinoma were reviewed and confirmed. Patients clinical records were reviewed, clinical data, age, history of prior operation on the breast, margin, and tumor size were abstracted. Radiological findings were taken as the written impression documented in the clinical record and images were not reinterpreted. Surgical treatment was a wide-local excision.

## **RESULTS**

All patients were female. One was non menopausal, two was perimenopausal and two was postmenopausal. The mean age was 49 years. No patient had a diagnosis of familial adenomatous polyposis and a prior history of desmoid tumors. A 44-year-old woman had undergone an excisional biopsy for fibroadenoma at the same site 4 years previously. Another 58-year-old woman was treated 8 years previsouly for a controlateral breast carcinoma and she had mastectomy with axillary lymphadenectomy followed by chemotherapy and radiotherapy and hormonotherapy by Tamoxifen. This patient presented with two masses in the right breast. All patients presented with a palpable mass. Four patients were presented with physical findings suspicious for carcinoma. The lesion involved the right breast in 4 cases. The lesions ranged from 10 to 40 mm (tab 1).

Mammography was performed in all patients and visualized tumors as irregular uncalcified hyperdense mass suspicious for carcinoma in four patients (fig1). Breast ultrasound (fig2) was found to have a solid, spiculated irregular hypoechoic masses with posterior shadowing in four patients. Although, one patient had unusual benignlike sonographic characterized by circumscribed borders and posterior acoustic enhancement (fig3-4). No patient underwent preoperative magnetic resonance imaging (MRI) of the breast. One patient had preoperative a core biopsy that was interpreted as benign breast tissue with fibromatosis. All five patients had wide local excision with wide margins (fig5). The histopathological exam showed that all the lesions were composed of a spindle cell (fig6) proliferation forming sweeping or interlacing fascicles. The cellularity varied from mild to moderate. A variable amount of collagen was present and was predominantly located in the center of the lesions. Estrogen and progesterone receptor testing were not performed on the specimen. Neither hormonotherapy nor radiotherapy was done for our patients. No reccurence was observed. After a follow-up period ranging from 12 months to 16 years all patients are well and disease-free.

### **DISCUSSION**

Fibromatosis, also termed a desmoid tumor, is a group of soft tissue tumors that may arise from musculoaponeurotic structures,in many anatomic locations of the body (5, 6). Although it is relatively benign, it is locally aggressive and has a tendency to recur without metastatic potential (7). Breast fibromatosis is exceedingly rare and often misdiagnosed, comprising only 0.2% of breast tumors. As an extra-abdominal desmoid tumor, Fibromatosis of the breast is extremely rare, comprising 3% of soft tissue tumors and accounting for less than 0.03% of all neoplasms (1, 2, 6). The first case was reported in 1923 (8). Breast fibromatosis originates from the pectoralis major muscle or rarely from the breast parenchyma, its etiology remains unclear; however, there have been a few reported cases associated with genetic disorders such as Gardner syndrome, familial adenomatous polyposis, silicone breast implants, and trauma (9, 10).

Most cases are reported in women, with six cases reported in men (3,8). These lesions affect patients of many ages, from 18 to 70 years, in our reported cases, age ranges from 38 to 59 years. Clinically, breast fibromatosis presents as a firm mobile palpable mass suspicious of malignancy that may adhere to the chest wall, sometimes with dimpling or retraction of the skin (2). In our patients, the only clinical finding was the presence of the nodule with no other sign or symptom, such as pain, skin retraction, or nipple secretion. There is no axillary lymph node at palpation. The lesions are most commonly unilateral (6, 7). Similar to that which was observed in our series.

Breast fibromatosis frequently shows typical mammographic and sonographic features that may be indistinguishable from those of breast cancer (6,11). Mammographically, breast fibromatosis appears as irregular uncalcified hyperdense masses with spiculated margins that mimic breast cancer (12). In one serie, fibromatosis was visible in mammography in only one third of cases. The explication is that lesions arise from musculoaponeurotic structures and this anatomic region of the body is not well explorated by mammography. (7,13). By sonography, desmoid tumors are frequently poorly marginated, hypoechoic masses with a thick echogenic rim and posterior attenuation (12, 13). Benign appearances have also been reported and fibromatosis may be mistaken for a fibroadenoma (13). This case of benignlike sonographic and Mammographic findings was revealed in our pevious series. There are few reports of the use of MRI in imaging of breast desmoid tumors. In

US Open Cancer & Tumor Journal Vol. 1, No. 1, October 2014, pp. 1-9, Available online at <a href="http://arepub.com/Journals.php">http://arepub.com/Journals.php</a>

addition to being used as a diagnostic tool, MRI imaging also has a role in preoperative planning if a pathological diagnosis has been made prior to surgery or in cases of recurrent disease. By MRI, desmoid tumors appear as illdefined, hypo- to isointense masses on T1- weighted images and as heterogeneously hyperintense masses on T2-weighted images. They show suspicious, slow enhancement after contrast administration (14, 15). At histopathology it is important to differentiate fibromatosis from other breast spindle cell tumors such as fibrosarcoma or malignant myoepithelioma as treatment varies depending on the pathology. The lesions have irregular margins, with spindle cells infiltrating the parenchyma and surrounding normal parenchymal elements. The entrapped ductal and lobular units may show mild cellular atypia; however, the spindle cells are usually uniform with a low mitotic index. The pathognomic appearance of fibromatosis has been described as blandlooking spindle cells forming interlacing bundles with positivity of immunohistochemical markers for vimentin and smooth muscle actin supporting the diagnosis (15, 16, 17). Estrogen and progesterone receptor testing were not performed on the specimen in all case. A spindle cell lesion may be suspected on review of core needle biopsy material. When a preoperative diagnosis is suspected as a result of a core needle biopsy, appropriate preoperative planning can be conducted to direct a definitive, single-step surgery (7). One patient in our series underwent core needle biopsy when we suspected a neoplasic lesion and lumpectmy was indicated.

The first line of treatment for breast fibromatosis is surgical excision with wide margins. There is agreement of how to surgically manage fibromatosis involving the breast alone, however in cases where the chest wall is involved there remains controversy as to how surgically aggressive one should be in order to balance between adequate excision and patient morbidity (7). Prior series have reported recurrence rates after surgery ranging from 18–27%, with most recurrences occurring within the first 2 years of treatment (7,18). Margin status has been associated with recurrence in a case series of breast desmoids reported by Wargotz et al (18). Other factors found in series of extra-abdominal desmoid tumors to be associated with recurrence include larger tumor size and younger age (19). In our series, the lesions ranged from 10 to 40 mm and there is no reccurence after a follow-up period ranging from 12 months to 16 years. The absence of reccurence is due to the wide margins ranging from 1 cm to 3 cm.

# **CONCLUSIONS**

In breast fibromatosis, most patients present with a palpable breast mass, which is suspicious for malignancy both clinically and radiographically.

Needle core biopsy usually suggests a spindle cell lesion, this aids in preoperative planning to minimize the number of procedures patients require. Therapy for desmoid tumors of the breast remains surgical and no strong predictors of recurrence exist. It seems prudent to strive for negative margins at the time of surgical resection, if feasible.

However, when destructive procedures such as extensive chest wall resections are necessary to achieve a complete resection, observation or a trial of radiation or adjuvant therapy is reasonable.

### REFERENCES

[1] Ackman JB, Whitman GJ, Chew FS. Aggressive fibromatosis AJR Am J Roentgenol. 1994; 163:544.

- [2] Thomas V. Taylor, MD and al. Bilateral Breast Fibromatosis: Case Report and Review of the Literature. Journal of Surgical Education. 2011; 68: 320-325.
- [3] Macchetti AH, Marana HR, Ribeiro-Silva A. Fibromatosis of the male breast: a case report with immunohistochemistry study and review of the literature. Clin Sao Paulo Brazil. 2006;61:351-354.
- [4] Bombonati A, Parra JS, Schwartz GF, Palazzo JP. Solitary fibrous tumor of the breast. Breast J. 2003;9:251.
- [5] Rosen P, Oberman H. Tumors of the Mammary Gland. Vol 7. Washington, DC: Armed Forces Institute of Pathology; 1993.
- [6] Hae Kyoung Jung, MD, Eun-Kyung Kim, MD. Breast Fibromatosis Showing Unusual Sonographic Features. J Ultrasound Med 2010; 29:1671–1674.
- [7] Neuman HB, Brogi E, Ebrahim A, Brennan MF, Van Zee KJ. Desmoid tumors (fibromatoses) of the breast: a 25-year experience. Ann Surg Oncol 2008; 15:274–280.
- [8] Burrell HC, Sibbering DM, Wilson AR. Case report: fibromatosis of the breast in a male patient. Br J Radiol 1995; 68:1128–9.
- [9] Haggitt RC, Booth JL, Bilateral fibromatosis of the breast in Gardner' syndrome. Cancer 1970; 25:161–166.
- [10] Schiller VL, Arndt RD, Brenner RJ. Aggressive fibromatosis of the chest associated with a silicone breast implant. Chest 1995; 108:1466–1468.
- [11] Erguvan-Dogan B, Dempsey PJ, Ayyar G, Gilcrease MZ. Primary desmoid tumor (extraabdominal fibromatosis) of the breast. AJR Am J Roentgenol 2005; 185:488–489.
- [12] Basak Erguvan-Dogan, Peter J. Dempsey. Primary Desmoid Tumor (Extraabdominal Fibromatosis) of the Breast. AJR 2005; 185:488–489.
- [13] Katrina N. Glazebrook, Carol A. Reynolds. Mammary Fibromatosis. AJR 2009; 193:856–860.
- [14] Nakazono T, Satoh T, Hamamoto T, Kudo S. Dynamic MRI of fibromatosis of the breast. AJR 2003; 181:1718–1719.
- [15] Michael J. Plaza, Monica Yepes. Breast Fibromatosis Response to Tamoxifen:Dynamic MRI Findings and Review of the Current Treatment Options. Radiology Case. 2012 Mar; 6(3):16-23.
- [16] Abd el-All HS. Breast spindle cell tumours: about eight cases. Diagn Pathol. 2006 Jul 22;1:13. PMID: 16859566.
- [17] A Li, CY Lui, M Ying. Case of fibromatosis of male breast. Australasian Radiology (2007) 51, B34–B36.
- [18] Wargotz ES, Norris HJ, Austin RM, Enzinger FM. Fibromatosis of the breast. A clinical and pathological study of 28 cases. Am J Surg Pathol 1987; 11:38 45.

[18] Gronchi A, Casali PG, Mariani L, et al. Quality of surgery and outcome in extra abdominal aggressive fibromatosis: a series of patients surgically treated at a single institution. J Clin Oncol 2003; 21:1390–7.

[19] Janinis J, Patriki M, Vini L, Aravantinos G, Whelan JS. The pharmacological treatment of aggressive fibromatosis: a systematic review. Ann Oncol 2003; 14:181–90.

Table 1: Detailed summary of patient data

PATIENTS	GENDER	AGE	SIDE	QUADRANT	SIZE	RADIOLOGIC	FOLLOW
					(mm)	SUSPICIOUS LESION	UP (year)
1	F	46	RIGHT	UIQ	40	YES	2
2	F	58	RIGHT	UIQ	12	YES	16
					10		
3	F	38	RIGHT	LIQ	10	YES	13
4	F	59	LEFT	UIQ	20	YES	10
		4.4	DIGHT	-	40	NO	
5	F	44	RIGHT	UB	40	NO	1

UIQ: Upper inner quadrant, LIQ: Lower inner quadrant , UB: Upper breast.

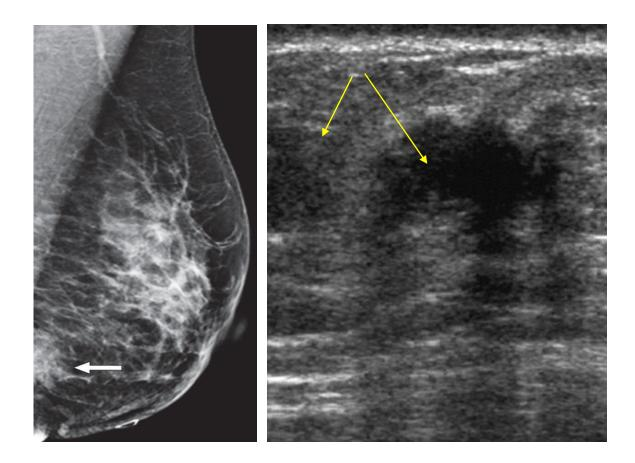

**Figure 1:** digital mammograms show irregular mass that is incompletely included on films

**Figure 2 :** Sonography image shows irregular, hypoechoic tumor

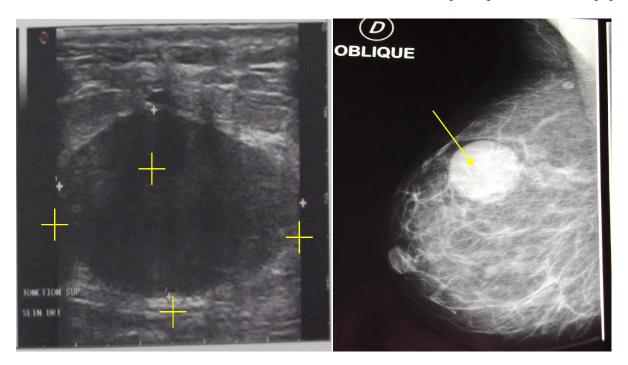

**Figure 3, Figure 4:** benignlike sonographic and Mammographic findings fibromatosis may be mistaken for a fibroadenoma

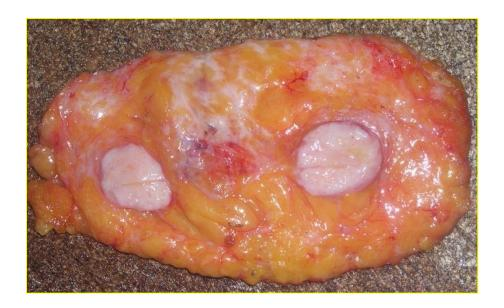

Figure 5: Surgical specimen showing excision with wide margins

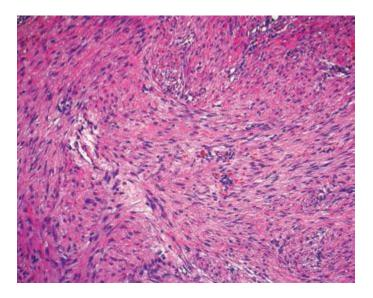

Figure 6: Uniform spindle cells without nuclear atypia are arranged in storiformconfiguration. ( ×400)